



मिशन होप

गीता कानौनी दिल्ली

विषय :

निवेदन यह है कि मेरा अनमोल कुमार 510 अजय कुमार जिनकी उम्र 4 वर्ष तथा वह कैंसर से पीड़ित है डाक्टर ने मेरे बच्चे के इलाज के लिए जो खर्च बताया वह देने में असमर्थ है। कृपा करके आप मेरी मदद करें, ताकि मैं अनमोल का इलाज पूरा कर सकूँ एवं अनमोल के लिए दवाईयाँ प्रदान करें। आप अति कृपा होगी

धन्यवाद

प्राप्ति



10/8/2019  
Accepted by Mission Hope

अजय कुमार



डा. बी. आर. अम्बेडकर संस्थान रोटरी कैंसर अस्पताल  
Dr. B.R. Ambedkar Institute Rotary Cancer Hospital

अ

DR. B.R. AMBEDKAR INSTITUTE, NEW DELHI

T

अस्पताल

अस्पताल

IRCH No. 217980

Reg. Date-05/09/2018 PREMISES

Clinic Paed. Lymphoma Leukemia Clinic

Clinic No. 19887/2018

Dept. MEDICAL ONCOLOGY

General



एकक/Unit

विभाग/Dept.

नाम/Name

Name ANMOL KUMAR

UHID-103977624

Regn. No.

S/O- AJAY KUMAR

Sex/Age M/43

जन्म तिथि/Date of Birth

Phone No. 8969962707

Room 13 (Shift Afternoon)

Address VILL LAHLADPUR THANA, JANTA BAZAR DIST CHAPRA, BIHAR, INDIA

Room 1085  
Teaching block  
OPR-8  
give biopsy numbers

निदान/Diagnosis

2 GCT + 2 RMS

दिनांक/Date

उपचार/Treatment



S. AFP  
S. BhCG  
AFP  
3 unit blood donation  
F/U on 6/09/18

AIIMS Main  
Blood Bank

Deepa

8:30  
07/09/18  
(5)

Mitika  
Madan  
BHCG - 1.2  
AFP - 0.90  
S. creat 0.57

6/9/18 - Ped Surgeon Dr Sandeep Sir's  
urgent reference for - true cut biopsy  
- Gistomy.  
(as anies  
Sketches by  
Snowla)

h  
6/9/18

अमृतदान-जीवन का बहुमूल्य उपहार/ORGAN DONATION - A GIFT OF LIFE

O.R.B.O., AIIMS, 26588360, 26593444, www.orbo.org Helpline - 1060 (24 hrs service)

बाहर से आने वाले रोगियों के लिए धर्मशाला की सुविधा उपलब्ध है/Dharamshala facility is available for outstation patients





डा. बी. आर. अम्बेडकर संस्थान रोटरी कैंसर अस्पताल  
Ambedkar Institute Rotary Cancer Hospital

Sex/Age M/44

I.M.S. HOSPITAL

OPR-6

ent Department

IBITED IN HOSPITAL PREMISES

संस्था

DR. B.R.A. IRCILAHNS, NEW DELHI

IRCH No. 217980

Clinic Paed Surgery Clinic

Deptt. PEDIATRIC SURGERY-IRCH

General

रजिस्ट्रार

नाम

Name ANMOL KUMAR

नम

S/O. AJAY KUMAR

Phone No. 8969W2707

Address VIII, LAHIA PUR THANA, JANTA BAZAR DST CHAPRA, BIHAR, INDIA

Name

Reg. Date-06/09/2018

Clinic No. 3652/2018



UHD-103977624

Sex/Age M/44

Room 6 (Shift Afternoon)

10 दि० पंजीकृत सं०/O.P.D. Regn. No.

लिंग  
Sex

आयु  
Age

जन्म तिथि/Date of Birth

निदान/Diagnosis

RMS

103977624

दिनांक/Date

01/06/19

उपचार/Treatment

- Plan:

wt=14kg

① T. Active (200mg) 1 1/2 Tab 4 times/day X 10 days

② E. Cyp. Augmentin (200mg Amox/5ml) 5ml TDS X 7 days

③ Syp. LEE 5ml HS X 5 days

④ W/H any further chem. therapy

⑤ ACR/V on 10/6/19 c CBC

AIIMS

NAME 01/06/19

DATE

SIGN

10/6/19

Plan:

- R/V on 20/6/19 c CBC/LFT/KFT

DR. TAREK/SENIOR RESIDENT

आमंत्रित किए गए/ANALYSTHIC DEPARTMENT  
डॉ. बी. आर. अम्बेडकर संस्थान रोटरी कैंसर अस्पताल, नई दिल्ली-110028  
13, White House of Medical Sciences, New Delhi-110028

अंगदान-जीवन का बहुमूल्य उपहार/ORGAN DONATION - A GIFT OF LIFE

O.R.B.O., AIIMS, 26588360, 26593444, www.orbo.org Helpline - 1060 (24 hrs service)

बाहर से आने वाले रोगियों के लिए धर्मशाला की सुविधा उपलब्ध है/Dharamshala facility is available for outstation patients



डा. ब  
Dr. B.

DR. B.R.A. TRICHAHIMS, NEW DELHI

TRCH No. 217980

Reg. Date-05/09/2018

Clinic No. 19987/2018

Clinic Paed. Lymphoma Leukemia Clinic

Deptt. MEDICAL ONCOLOGY

Name ANMOL KUMAR

UHID-103977624

S/O- AJAY KUMAR

Sex/Age M/4Y

Phone No. 8969962707

Room 13 (Shift Afternoon)

Address VILL LAHLADPUR THANA, JANTA BAZAR DIST CHAPRA, BIHAR, INDIA

र अस्पताल  
er Hospital  
PITAL

OPR-6

ent  
AL PREMISES

HT-103166

D. Regn. No.

जन्म तिथि/Date of Birth

15.3kg  
105cm

6/5/8  
7/3

निदान/Diagnosis

Embryonal RMS (metastatic).

दिनांक/Date

उपचार/Treatment

16/10/18

CD/W Dr. Abhinav Biswas

Plan

Induction Chemo Rx (VAC) upto W8

Response Assessment

CECT (CAP)

2/11/18  
5/11/18  
6/11/18  
7/11/18  
8/11/18  
9/11/18  
13/11/18

1/7/19-8:30 AM  
2/7/19-8:30 AM  
3/7/19-8:30 AM  
4/7/19-8:30 AM  
5/7/19-8:30 AM  
8/7/19-8:30 AM  
9/7/19-8:30 AM  
10/7/19-8:20 AM  
12/7/19-8:30 AM  
17/7/19-8:30 AM  
18/7/19-8:30 AM  
19/7/19-8:30 AM  
22/7/19-8:30 AM  
23/7/19-8:30

RT → 45Gy/25# 5wks to tumor bed in pelvis scan  
WLI 15Gy/10# 2wks If lung ds not responding to chemo Rx.

Further Chemo Rx EVAC upto W13

AdU

Serial CT film to be discussed in RTIC  
Anaesthesia clearing (HMO; LFT, ICA)  
Chest X-ray PA view

अंगदान-जीवन का बहुमूल्य उपहार/ORGAN DONATION - A GIFT OF LIFE

O.R.B.O., AIIMS, 26588360, 26593444, www.orbo.org Helpline - 1060 (24 hrs service)

बाहर से आने वाले रोगियों के लिए धर्मशाला की सुविधा उपलब्ध है/Dharamshala facility is available for outstation patients





**ALL INDIA INSTITUTE OF MEDICAL SCIENCES (AIIMS)**  
New Delhi

UHID:	103977624	Reg Date:	05/09/2018 01:53 PM
Patient Name:	Mr. ANMOL KUMAR	Age:	4 years 8 days
Sex:	Male	Department:	National Drug Dependence Treatment Centre (NDDTC)
Unit Name:	Unit-I	Unit Incharge:	Dr. Sandeep Agarwal

Sample Details: LOI-130918030-BP (Bone Marrow)      Collection Date : 13/09/2018 09:54 AM

Report Generated on: 15/09/2018 10:17 AM

**BMA BMT PS**

Report: Cellular bone marrow preparation shows haematopoietic cells of all series (M:E=3:1).

No metastatic tumor cells are seen in this preparation.

Peripheral smear is unremarkable.

Adv : Correlation with bone marrow biopsy.

Consultant Incharge Dr Amar Ranjan.

Authorized Signatory

**NOT FOR OFFICIAL PURPOSES**  
We have cross this document to prevent from misuse



**Department Of Pathology**  
**All India Institute Of Medical Sciences**  
**Delhi**

Tel: +91-11-26588500/26588700; Fax: +91-11-26588500/26588700

Patient Name:	Anmol Kumar	Acc. No:	1838663
F/H Name:	Ajay Kumar	Hosp. Reg. No.:	217980
Age/Sex:	4 Y/Male	UHID No.:	---
Clinic/Dept/Unit:	Dr. B.R. A. IRCH/Unit 1	Consultant Incharge:	Dr. N/A
Consultant Incharge:	Dr. N/A	Reporting Date:	25-09-2018
Reg Date:	13-09-2018		

**Histopathology Report**

**Report Findings:**

Bone marrow biopsy is fragmented, however shows hematopoietic cells of all three series. There is no evidence of metastasis by rhabdomyosarcoma in the sections examined.

Reporting Incharge: Dr. Saumyaranjan Mallick

Reporting SR: Dr. Jayati

Verify By: Dr. Christabella

**NOT FOR OFFICIAL PURPOSES**  
We have cross this document to prevent from misuse  
MISSION HOPES  
RIGHT RESERVE





**Department Of Pathology**  
**All India Institute Of Medical Sciences**  
**Delhi**

Tel: +91-11-26588500/26588700; Fax: +91-11-26588500/26588700

Patient Name: Anmol Kumar  
F/H Name: Ajay Kumar  
Age/Sex: 4 Y/Male  
Clinic/Dept/Unit: Paediatric Surgery/Unit 1  
Reg Date: 08-09-2018

Acc. No: 1837827  
Hosp. Reg. No.: 103977624  
UHID No.: —  
Consultant Incharge: Dr. N/A  
Reporting Date: 18-09-2018

**Histopathology Report**

**Report Findings:**

Tru-cut biopsy from gluteal mass shows features of a malignant small round cell tumor with areas of necrosis. The tumor cells show variable immunopositivity for Desmin and myogenin.  
Overall features are those of an embryonal rhabdomyosarcoma.

Reporting Incharge: Dr. Adarsh Barwad

Reporting SR: Dr. Jayati

Verify By: Dr. Supraja K.S.

MISSION HOSPITALS  
**NOT FOR OFFICIAL PURPOSES**  
We have cross this document  
prevent from misuse  
RIGHT RESERVE



# RADIOLOGY UNIT

Dr. B. R. Ambedkar Institute Rotary Cancer Hospital  
All India Institute of Medical Sciences, New Delhi-110029

Patient Name: Mr. Anmol Kumar	Age/Gender: 4 Years and 3 Months / M
Patient UHID : 103977624	IRCH No : 217980
Accession No : 686524	Location : MO OPD
Date of Examination : 04-DEC-2018 12:43 PM	

Procedure: **CECT of Chest, Abdomen & Pelvis.**

Clinical background: metastatic RMS pelvis - lung metastases on chemotherapy, for response assessment.

## Chest

Both lungs: Discrete soft tissue density nodules seen in bilateral lung fields RUL- 2, RLL-1, RLL- 1, LUL- 2.

Mediastinum: Normal, No lymph node enlargement.

Trachea, main bronchi: Normal.

Serosal spaces: No pleural or pericardial effusion.

As compared to the previous CT dated 7/9/18, there is significant decrease in the number and size of the lung nodules and resolution of the pleural effusion on the right side.

## Abdomen & Pelvis

Liver: Normal. No focal lesion.

CBD/ Gall bladder: Normal.

Pancreas: Normal.

Spleen: Normal.

Both kidneys/ ureters: Normal. No hydronephrosis.

Retroperitoneum/ vessels: enlarged enhancing node is seen along the right external iliac chain measuring 9.5 mm SAD.

Free fluid: No ascites.

Urinary bladder: Normal.

Additional information: There is an illdefined hypoenhancing soft tissue lesion of size 3.6 x 1.8 cm is seen in the right lateral pelvic wall in the right ischiorectal fossa with few foci of calcification within- likely residual mass lesion.

Anterior wedging of the D5 vertebra seen.

Comparison: As compared to the CT dated 7/9/18, there is significant > 50% decrease in the size of the primary lesion and lung metastases- s/o partial response.

Impression: K/C/O pelvic rhabdomyosarcoma, on chemotherapy present scan shows, illdefined hypoenhancing soft tissue lesion in the right ischiorectal fossa with lung metastases.

Radiologist: Dr. Karthika S / Dr. Sanjay Thulkar



# FOCUS IMAGING & RESEARCH CENTRE PVT. LTD.

• NUCLEAR MEDICINE • DIAGNOSTIC RADIOLOGY • NON-INVASIVE CARDIOLOGY • NEURO-ELECTROPHYSIOLOGY • LABORATORY MEDICINE • PREVENTIVE HEALTHCARE



ACCREDITED BY NABH FOR MEDICAL IMAGING SERVICES AS PER SCOPE



## INTRODUCTION OF THE ALL NEW STATE OF ART PET-CT SUITE

CT SUITE / MRI 3T / CARDIAC CT / 4D ULTRASOUND / COLOR DOPPLER / ECHO / TMT / DIGITAL X-RAY / MAMMOGRAPHY / BMD / EEG / EMG / NCV / VEP / ECG / LABORATORY MEDICINE



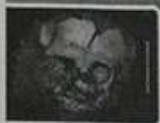

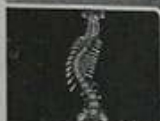

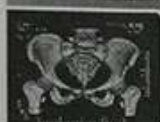

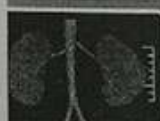

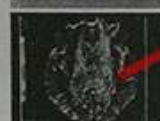

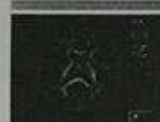

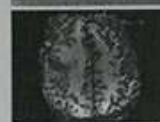

Permanent ID : P1035570

Registration No.: 101859256

Patient Name: Mst. ANMOL KUMAR

Age/Sex: 4 Yrs Male

ID Card No.:

Referred By: Dr. Padiatric Surgery

Referring Hosp.: AIIMS Hospital

Mobile No.

8969962707

Registration Dt./Tm.: 06/09/2018 18:36:44

Report Dt./Tm.: 08/09/2018 16:19:52

Validation Dt./Tm.: 08/09/2018 16:19:52

Printed Dt./Tm.: 08/09/2018 18:49:37

rectum are displaced towards left side with ill distinct interface with the mass. The mass is seen extending upto the pelvic side wall on left side closely abutting the obturator internus muscle. Posterosuperiorly, the lesion is seen extending to the presacral space anterior to the 5<sup>th</sup> sacral vertebra. The coccygeal segment are draped along the posterosuperior aspect of the mass.

Multiple foci of calcifications seen within the mass. No obvious fat density of fluid seen within the mass.

Multiple discrete and conglomerate heterogeneously enhancing mass seen in the presacral space largest of them measuring ~ 31 mm TR x 27 mm AP x 36 mm CC. Multiple heterogeneously enhancing necrotic mass seen in the right iliac fossa involving the iliopsoas muscle largest measuring ~ 48 mm TR x 38 mm AP x 47 mm CC. The mass is seen splaying the external and internal iliac vessels on right side. The branches of the internal iliac vessels are completely encasing by the mass. The external iliac vessels are draped along the anterior aspect of the mass.

A heterogeneously enhancing mass measuring ~ 20 mm TR x 20 mm AP x 22 mm CC seen in the root of the penis on right side.

Necrotic lymphnodes seen along the internal iliac vessel on right side largest measuring ~ 12.5 mm TR x 12.5 mm AP x 18 mm CC.

Discrete lymphnodes seen in the right inguinal location largest of them measuring ~ 11.8 mm TR x 7.7 mm AP x 9.7 mm CC.

URINARY BLADDER is distended. No obvious calcification or mass lesion seen.

Fecal loading of the large bowel loops.

Bowel loops appear normal.

No significant lymphnodes in mesentery or retroperitoneum.

No free fluid is seen in the peritoneal cavity.

Rest of the visualized bones and joints are normal.

## FOCUS... HEALTHCARE BEYOND IMAGINATION™

Corporate Office &

Diagnostic Facilities:

Laboratory Medicine Hub:

Focus Helpline Numbers:

C-10, Green Park Extension, New Delhi-16 (MRI & 3 Tesla, General Radiology Division)

H-10, Green Park Extension, New Delhi-16 (PET-CT, MRI @ 3 Tesla, General Radiology Division, Cardiac CT Scan)

7/1-4, Yusuf Sarai Market, Aurobindo Marg, New Delhi-16 (Laboratory Medicine Division)

+91 11 42199991 | +91 11 42199992 | +91 11 42199993 | +91 11 49490909

Website: [www.focusimaging.co.in](http://www.focusimaging.co.in) | E-mail: [info@focusimaging.co.in](mailto:info@focusimaging.co.in)

ACCREDITED BY A.E.R.B. FOR RADIOLOGY SAFE PRACTICES

Focus Helpline Numbers For Laboratory Medicine Reports / Sample Collection queries: +91 11 42199999 • +91 9310483525 • +91 9310053365

The Logo & Mark of FOCUS... HEALTHCARE BEYOND IMAGINATION™ are Registered Trademarks of FOCUS IMAGING AND RESEARCH CENTRE PVT. LTD. Any Unauthorised Copying/Reproduction is Strictly Prohibited.

ON PANEL: CGHS, ESI, MCD, ECHS, DGHs

AN ISO 9001 : 2015 CERTIFIED HEALTHCARE FACILITY

ACCREDITED BY NABL FOR LABORATORY MEDICINE SERVICES AS PER SCOPE

DOWNLOAD OUR MOBILE APP FROM GOOGLE PLAY STORE







# FOCUS IMAGING & RESEARCH CENTRE PVT. LTD.

• NUCLEAR MEDICINE • DIAGNOSTIC RADIOLOGY • NON-INVASIVE CARDIOLOGY • NEURO-ELECTROPHYSIOLOGY • LABORATORY MEDICINE • PREVENTIVE HEALTHCARE



ACCREDITED BY NABH FOR MEDICAL IMAGING SERVICES AS PER SCOPE



## INTRODUCTION OF THE ALL NEW STATE OF ART PET-CT SUITE

PET-CT SUITE / MRI 3T / CARDIAC CT / 4D ULTRASOUND / COLOR DOPPLER / ECHO / TMT / DIGITAL X-RAY / MAMMOGRAPHY / BMD / EEG / EMG / NCV / VEP / ECG / LABORATORY MEDICINE



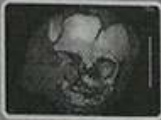

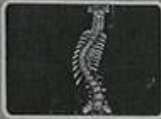

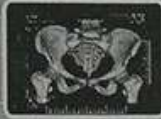

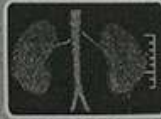

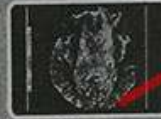

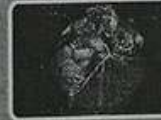

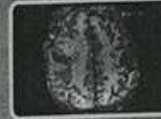

Permanent ID : P1035570

Registration No.: 101859256

Patient Name: Mst. ANMOL KUMAR

Age/Sex: 4 Yrs Male

ID Card No.:

Referred By: Dr. Padiatric Surgery

Referring Hosp.: AIIMS Hospital

Mobile No. 8969962707

Registration Dt./Tm.: 06/09/2018 18:36:44

Report Dt./Tm.: 08/09/2018 16:19:52

Validation Dt./Tm.: 08/09/2018 16:19:52

Printed Dt./Tm.: 08/09/2018 18:49:37

### CECT CHEST + WHOLE ABDOMEN

#### STUDY PROTOCOL:

SECTIONS OF APPROPRIATE THICKNESS WERE TAKEN AT ADEQUATE INTERVALS IN STATE OF ART MULTI DETECTOR CT SCANNER (500 SLICES/SEC) SO AS TO COVER THE REGION FROM ROOT OF NECK TO THE PUBIC SYMPHYSIS AFTER THE ADMINISTRATION OF I.V. (NON-IONIC) CONTRAST. FEW PLAIN SECTIONS WERE ALSO OBTAINED PRIOR TO CONTRAST ADMINISTRATION. POST PROCESSING WAS DONE ON ADVANCE WORK STATION TO OBTAIN CORONAL AND SAGITTAL SECTIONS.

QUANTITY OF I.V. (NON-IONIC) CONTRAST INJECTED: 10 ml.

COMPLICATIONS TO CONTRAST MEDIA: NONE

Clinical Information: Follow up case of pararectal mass.

#### CHEST:

Severe pleural effusion seen in right hemithorax with collapse of the right lung. There are areas of aerated lung seen in right upper and lower lobe lung.

Multiple discrete heterogeneously enhancing necrotic nodules and mass seen scattered in the both lungs largest of them measuring ~ 51 mm TR x 60 mm AP x 70 mm CC in the right upper and middle lobe lung and largest of them measuring ~ 24 mm TR x 21 mm AP x 25 mm CC in the left lower lobe lung. There are multiple enhancing nodules seen along the costal and diaphragmatic pleura on right side largest of them measuring ~ 33 mm TR x 12.5 mm AP x 46 mm CC along the medial costal and diaphragmatic pleura on right side.

A large heterogeneously enhancing mass measuring ~ 30 mm TR x 31 mm AP x 32 mm CC seen in the central region of the right lung completely encasing the bronchovascular bundle.

Heart and mediastinum are displaced towards left side.

Minimal pleural effusion seen in left hemithorax.

Mediastinal great vessels are normal in course and calibre.

Trachea is in midline with normal divisions at the carina.

Discrete FOCUS HEALTHCARE BEYOND IMAGINATION re-tracheal, subcarinal and

Corporate Office &

Diagnostic Facilities:

Laboratory Medicine Hub:

Focus Helpline Numbers :

C-10, Green Park Extension, New Delhi-16 (MRI @ 3 Tesla, General Radiology Division)

H-10, Green Park Extension, New Delhi-16 (PET-CT, MRI @ 3 Tesla, General Radiology Division, Cardiac CT Scan)

7/1-4, Yusuf Sarai Market, Aurobindo Marg, New Delhi-16 (Laboratory Medicine Division)

+91 11 42199991 | +91 11 42199992 | +91 11 42199993 | +91 11 49490909

Website: www.focusimaging.co.in | E-mail: info@focusimaging.co.in

Focus Helpline Numbers For Laboratory Medicine Reports / Sample Collection queries : +91 11 42199999 • +91 9310683825 • +91 9310683345

ACCREDITED BY A.E.R.B. FOR RADIOLOGY SAFE PRACTICES

The Logo of AERB is a registered trademark of AERB. All other trademarks are the property of their respective owners. All copyright notices are the property of their respective owners. All other notices are the property of their respective owners.

ON PANEL : CGHS, ESI, MCD, ECHS, DGEHS

AN ISO 9001 : 2015 CERTIFIED HEALTHCARE FACILITY

ACCREDITED BY NABL FOR LABORATORY MEDICINE SERVICES AS PER SCOPE

Focus Helpline Numbers For PET-CT Appointments / Queries : +91 11 49490901 • +91 11 49490902 • +91 11 49490903



6/9/2022: kindly issue Peds no.

  
Peds SR

~~10/9/20~~

Registered in Peds 1000 2022 today

History noted

CIDW Dr. Vicheth Tam

Care of Para Rectal mass.

→ D.D. - ? SCT  
? RMS

FMT -> RMS

① Dr. Samner Banskhi - Room no 5  
10/9/18 IRCA  
Med Onc.

② Dr. Suresh Agarwala Room no-6  
13/9/18 IRCA  
Peds

Sys PCM 8ml fbs x 2 day nurses

& Oral intake

Hypernatremia (10 + 10ml) BD SR Peds 2

Ad  
To get CECT chest  
abdomen, pelvis,  
perineum.

Review in PSOPD at  
9am - report  
(R.No. 35) 3rd floor.

12/9/2022  
FMT  
12/9/2022



सं०  
No.:-

1796149



संघीय गणराज्य

बिहार सरकार

Government of Bihar

योजना एवं विकास विभाग

(DEPARTMENT OF PLANNING AND DEVELOPMENT)

अर्थ एवं सांख्यिकी निदेशालय

DIRECTORATE OF ECONOMICS AND STATISTICS

जन्म प्रमाण-पत्र

**BIRTH CERTIFICATE**

(जन्म और मृत्यु रजिस्ट्रीकरण अधिनियम, 1969 की धारा-12/17 तथा बिहार जन्म और मृत्यु रजिस्ट्रीकरण नियमावली, 1999 के नियम 8/13 के अन्तर्गत जारी किया गया।)

(Issued under Section-12/17 of the Registration of Births and Deaths Act, 1969 and Rule 8/13 of the Bihar Registration of Births and Deaths Rules, 1999)

यह प्रमाणित किया जाता है कि निम्नलिखित सूचना मूल जन्म अभिलेख से ली गई है, जो कि (स्थानीय क्षेत्र).....

मौला के तहसील (अंचल/प्रखंड).....

जिला..... राज्य बिहार के रजिस्टर में दर्ज है।

This is to certify that the following information has been taken from the original record of birth which is the register for (local area/local body)..... of tahsil (anchal/block)..... of district..... of state Bihar.

नाम/Name..... लिंग/ Sex.....

जन्म तिथि/ Date of Birth..... जन्म स्थान/ Place of Birth.....

माता का नाम/ Name of Mother.....

पिता का नाम/ Name of Father.....

बच्चे के जन्म के समय माता-पिता का पता/.....

Address of Parents at the time of birth of the child.....

माता-पिता का स्थायी पता/.....

Permanent address of the Parents.....

पंजीकरण संख्या/ Registration No.....

टिप्पणी/ Remarks (if any).....

जारी करने की तिथि/ Date of issue.....

अधिकारी का हस्ताक्षर/ Signature of the issuing authority.....

अधिकारी का पता/ Address of the issuing authority.....

सिहर/ Seal.....

" प्रत्येक जन्म एवं मृत्यु का पंजीकरण सुनिश्चित करें/Ensure registration of every birth and death"